



ATERAL ₹-mlo

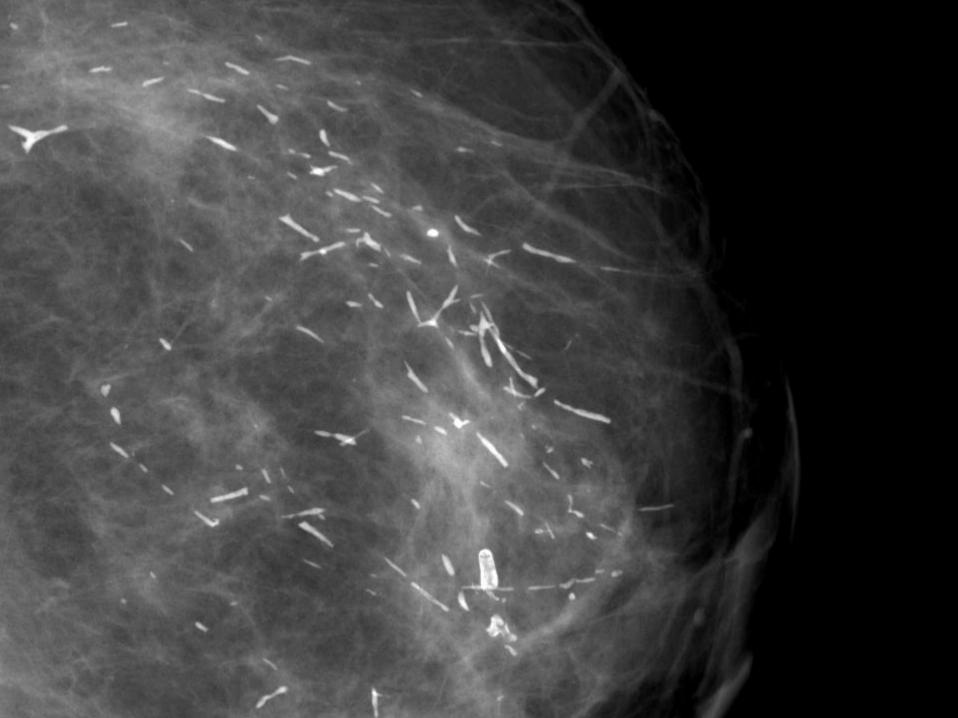

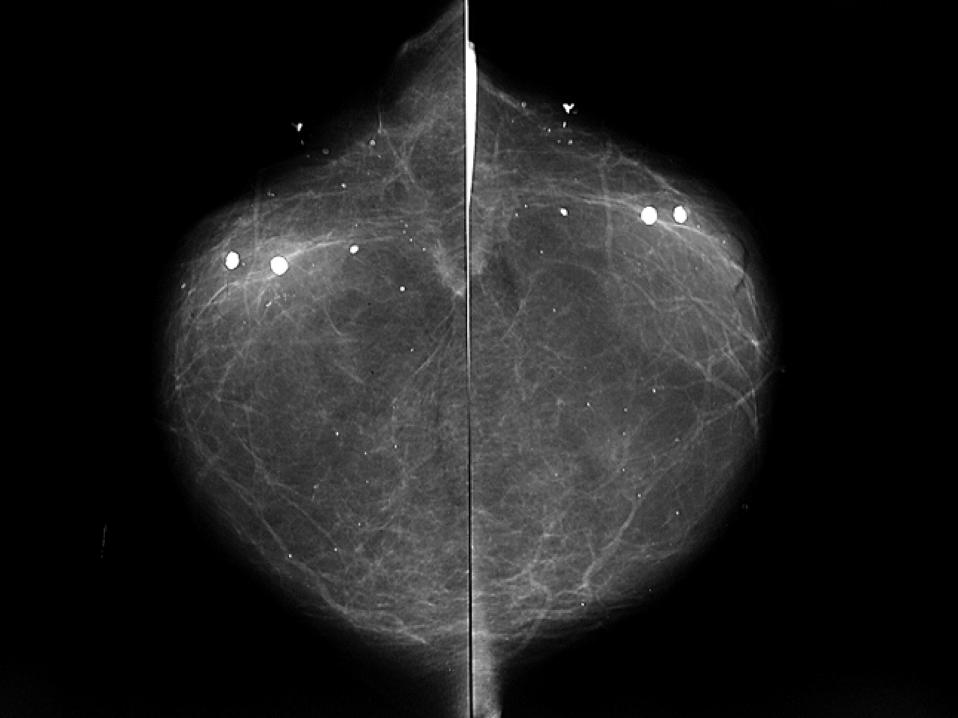

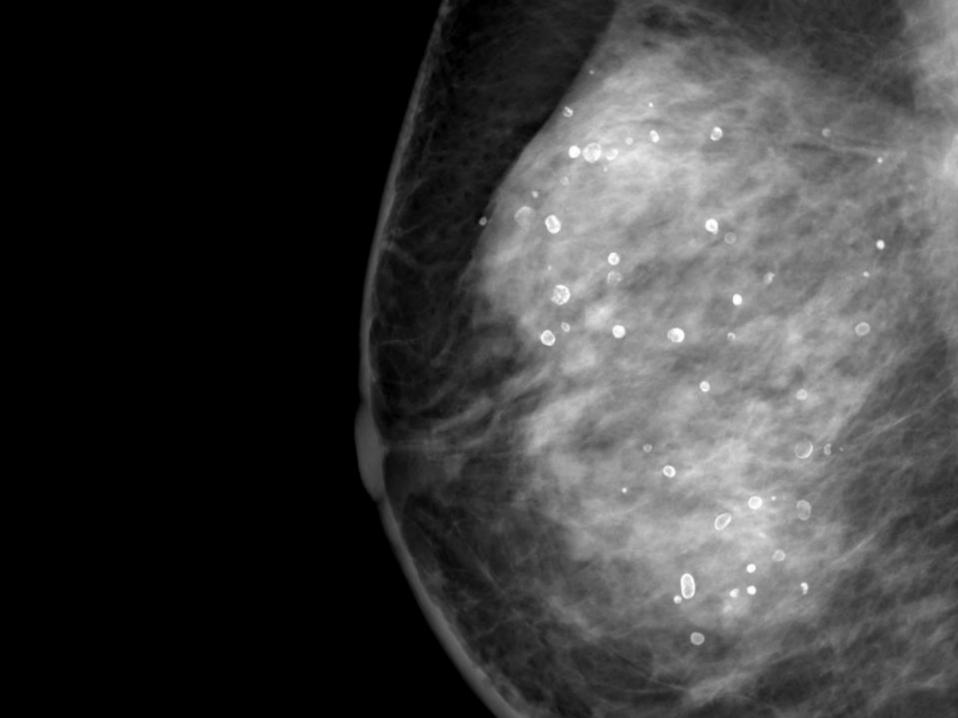

CALCIFICATIONS TYPICALLY BENIGN

- eggshell or rim
- suture
- dystrophic
- Milk of calcium

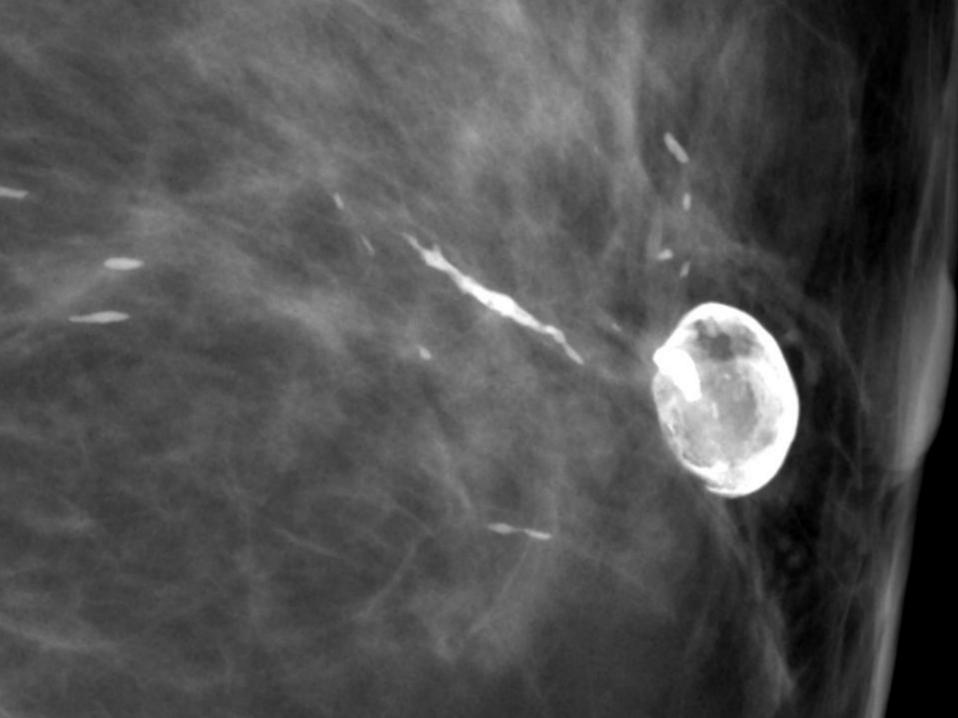

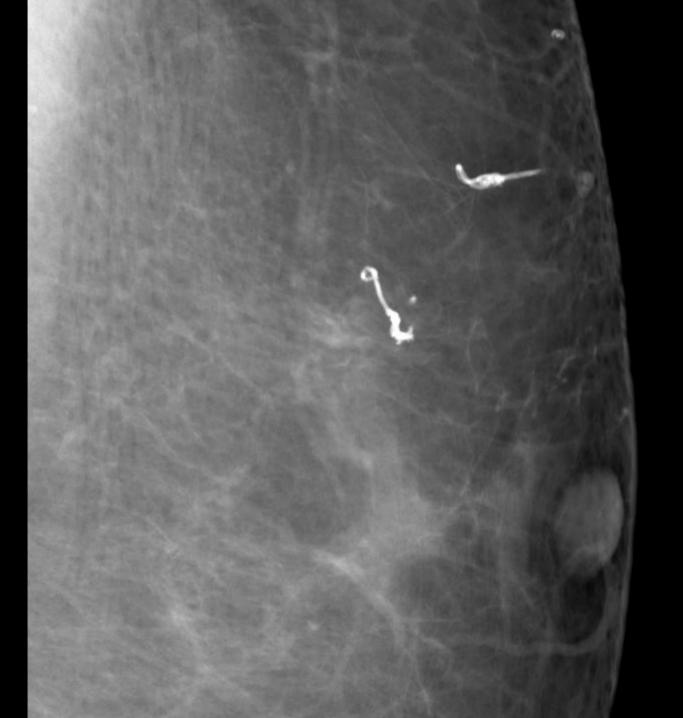

CALCIFICATIONS TYPICALLY BENIGN



milk of calcium

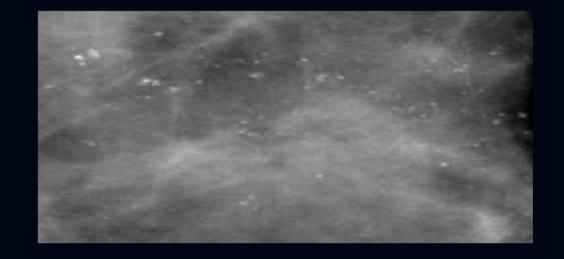

ML