









3=== * B C D E E B H I

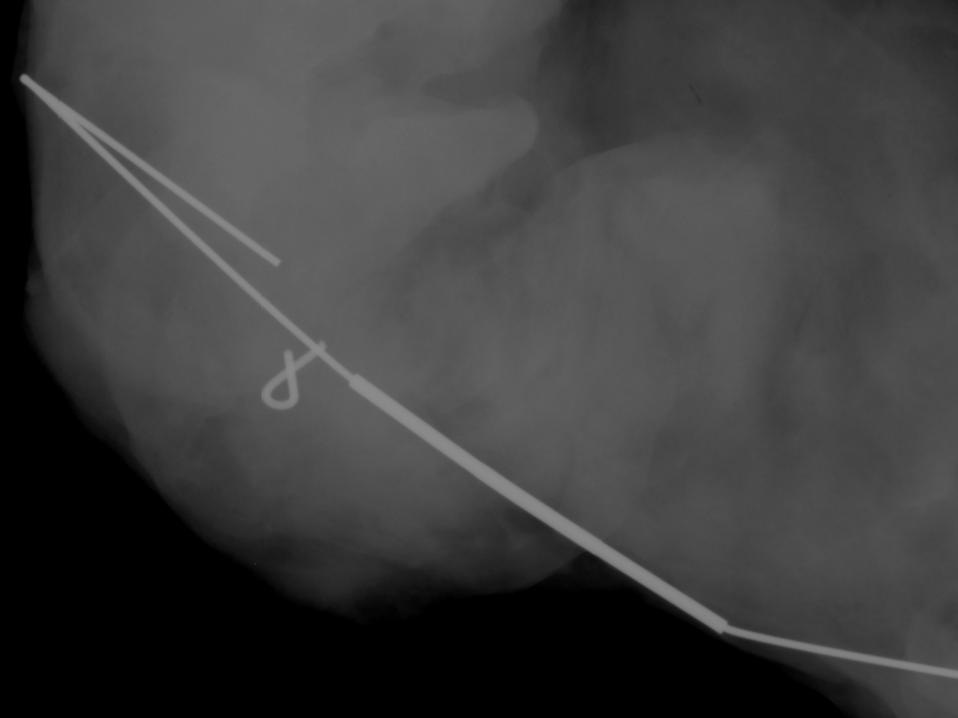

Case # 4

66 yr old woman with a previous LT mastectomy and reconstruction in 1990

 New tiny soft tissue mass with spiculated border lower outer posterior RT breast

Lesion NOT seen with U/S

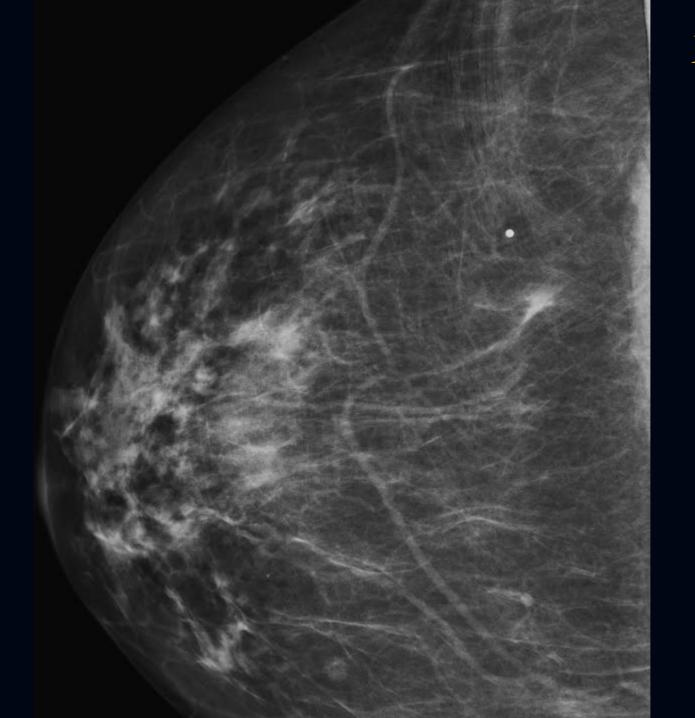

RT CC

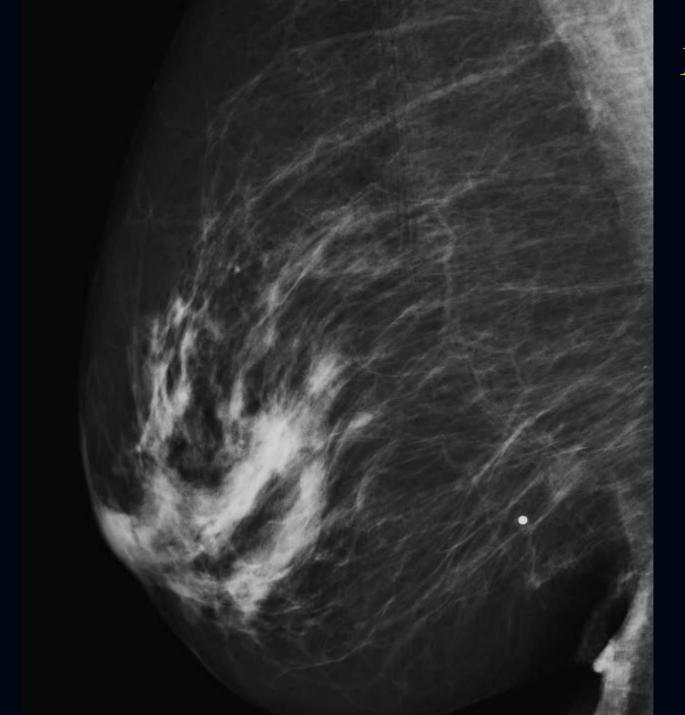

RTLAT

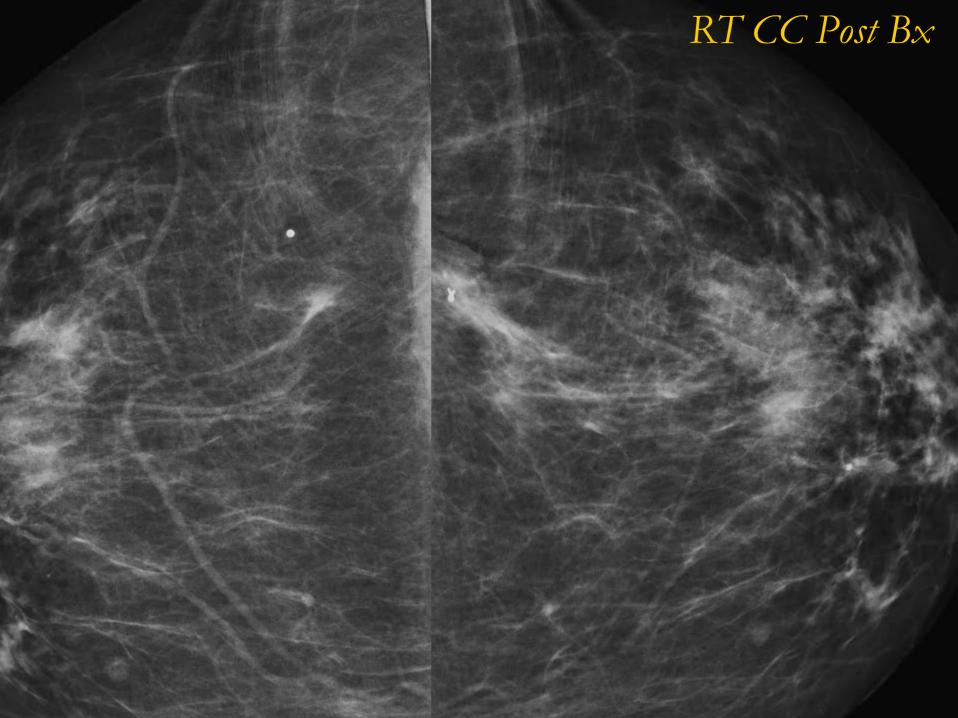

Percutaneous Stereo Core Biopsies

- At BCCA Vancouver Centre last year
- Total = 386
- Benign = 219
- Malignant = 118
- High Risk lesions = 49
- Cancer Detection Rate = 43.3%