

42 year old

New fine calcifications on screening mammogram

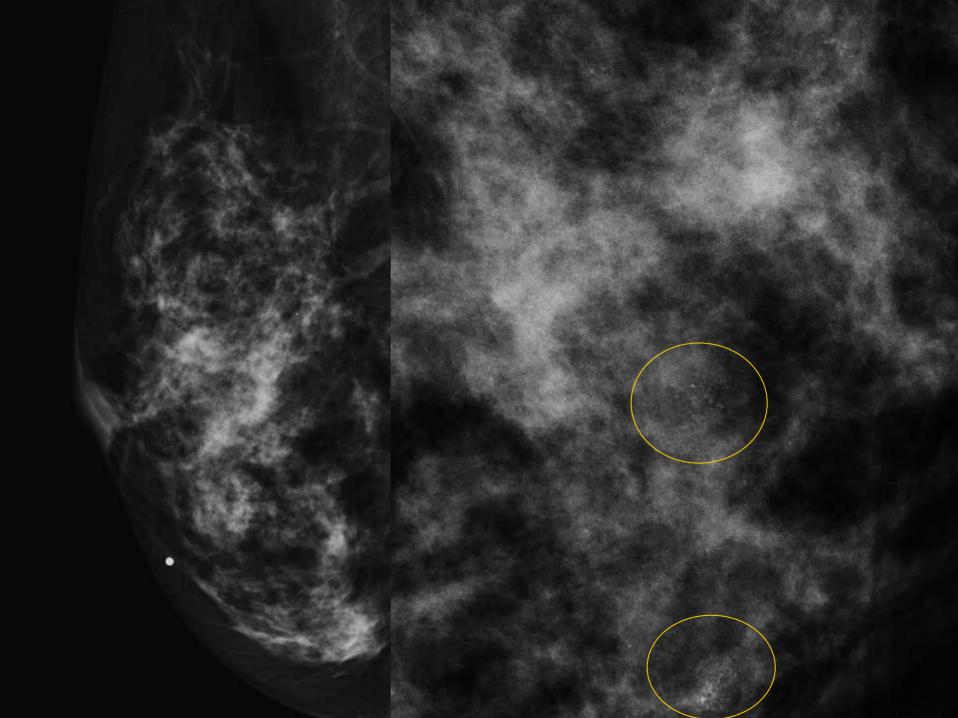

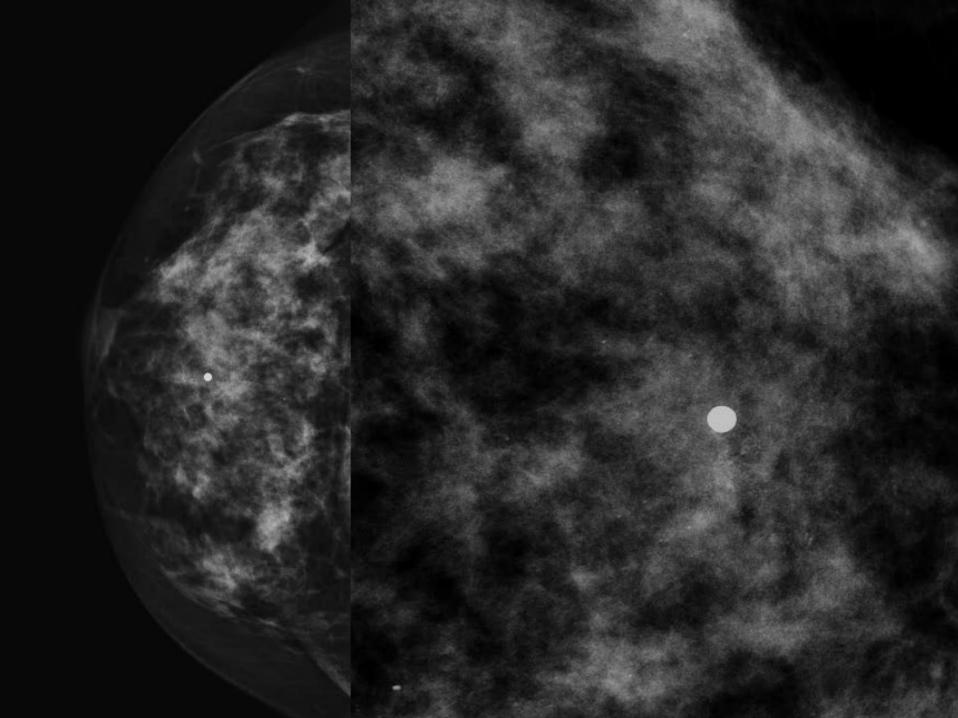

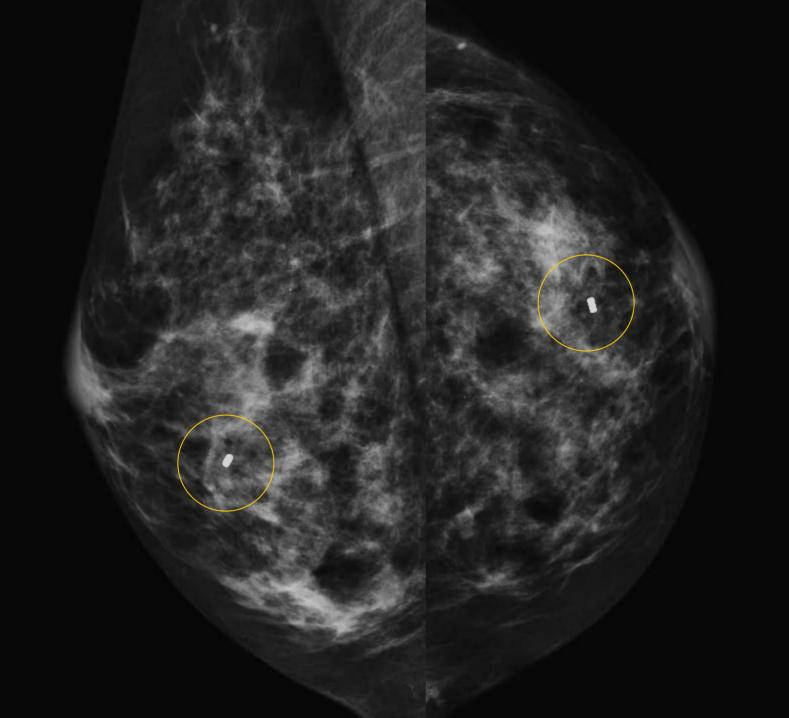

Case # 3

42 year old woman with suspicious calcifications within the Right breast on screening mammogram











